

The etiology and pathophysiology of COVID-19 associated acute kidney injury

Andrei Niculae¹, Mirela Tiglis², Tiberiu Paul Neagu³, Ana-Maria Nechita⁴, Ileana Peride¹, Ionel-Alexandru Checherita¹

¹ Clinical Department No. 3, "Carol Davila" University of Medicine and Pharmacy, Bucharest, Romania

² Clinical Department No. 14, "Carol Davila" University of Medicine and Pharmacy, Bucharest, Romania

³ Clinical Department No. 11, "Carol Davila" University of Medicine and Pharmacy, Bucharest, Romania

⁴ Departement of Nephrology and Dialysis, "S. Ioan" Emergency Clinical Hospital, Bucharest, Romania

ABSTRACT

Hospitalized COVID-19 patients often develop acute kidney injury (AKI), leading to increased mortality. In order to improve patients' survival rate, it is important to understand the pathophysiology mechanism of AKI. In this brief review, we highlight the most important elements of the etiology and pathophysiology of COVID-19 associated AKI. Acute tubular injury seems to be more frequent than prerenal azotemia in COVID-19 patients and collapsing glomerulopathy is the most encountered form of glomerular disease. Another important role in acute kidney injury seems to play immune cell infiltration, inflammation, endothelial injury and microvascular thrombi. Renin-angiotensin-aldosterone system is also important in the pathophysiology of COVID-19 associated AKI.

Keywords: COVID-19, AKI, etiology and pathophysiology, acute tubular injury, thrombotic microangiopathy, collapsing glomerulopathy

INTRODUCTION

The new coronavirus, severe acute respiratory syndrome coronavirus-2 (SARS-CoV-2), is affecting the entire global population and the disease caused by it was named coronavirus disease 2019, or COVID-19 [1,2]. COVID-19 clinical presentations varied from asymptomatic / mild symptoms to critical illness and mortality. Common symptoms include headache, myalgia, taste and/or smell abnormalities, sore throat, diarrhea, shortness of breath, and cough. The most encountered significant manifestation of infection is pneumonia. SARS-CoV-2 pneumonia is clinically characterized by fever, cough, dyspnea, and imagistically by chest bilateral infiltrates [3-7].

In addition to lung damage, in COVID-19 patients, other organs may be affected, including the kidneys [4, 7]. AKI is a frequently encountered com-

plication in hospitalized patients with COVID-19, with the incidence varying from 5% to 29%, causing increased length of hospital stay and mortality [8-12].

THE ETIOLOGY AND PATHOPHYSIOLOGY OF AKI IN COVID-19 PATIENTS

Various AKI etiologies have been identified in patients with COVID-19: complications caused by treatment, glomerulopathy, thrombotic microangiopathy, prerenal azotemia and acute tubular injury (Figure 1) [9,13-15].

Prerenal azotemia and acute tubular injury

Patients with COVID-19 may present at least one symptom that could cause hypovolemia (i.e. vomiting, fever, diarrhea). A study conducted by Mo-

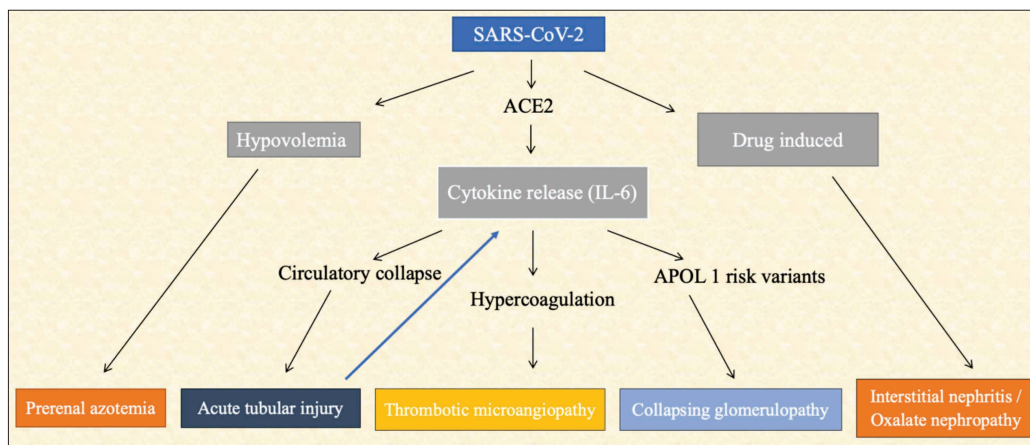

FIGURE 1. The etiology and pathophysiology of COVID-19 related to AKI [15].

SARS-CoV-2 = severe acute respiratory syndrome coronavirus-2;

ACE2 = angiotensin converting enzyme 2; IL-6 = interleukin 6; APOL 1 = apolipoprotein L1

hamed et al. revealed that almost 10% of patients with COVID-19 diagnosed with AKI have prerenal azotemia [9,13,16]. In comparison with the general population, in COVID-19 patients, the etiology of the vast majority of AKI patients (almost 60%) is represented by acute tubular injury (from toxic or ischemic causes). These findings were emphasized by several studies based on kidneys histopathological examination [9,17-19].

It is demonstrated that hyperinflammation is an important factor in the pathogenesis of COVID-19. The main cytokine that propels hyperinflammation in COVID-19 patients is interleukin 6 (IL-6). It seems hyperinflammation associated with COVID-19 could cause acute tubular injury. It is also proven that in patients with AKI, an increased level of IL-6 could produce lung damage [18,20-23].

Additionally, there are other elements that can contribute to the development of acute tubular injury and/or prerenal azotemia (Table 1) [24,25].

TABLE 1. Elements that can contribute to the development of AKI in COVID-19 patients [24,25]

- Direct viral infection (controversial)
- Rhabdomyolysis
- Hypoxia
- Hypotension
- Nephrotoxic drugs (i.e. antivirals, antibiotics)
- Low cardiac output

Glomerulopathy

The most frequent form of glomerular disease associated with COVID-19 is collapsing glomerulopathy. This type of glomerular disease is common in patients with viral infections like Epstein-Barr, cytomegalovirus or HIV. Some studies have shown that this glomerulopathy is associated with non-severe COVID-19, more common in Afro-American patients

frequently associating APOL1 risk genotypes [14,26-29]. Different types of glomerular diseases have also been reported in patients with COVID-19 (i.e. immunoglobulin A nephritis, ANCA-vasculitis, minimal change disease, anti-glomerular basement membrane disease, membranous nephropathy), which may show that there is no link between them and COVID-19, and they could be incidental [14,30-32].

Thrombotic microangiopathy

Studies have demonstrated that patients with COVID-19 present a higher incidence of lung macrovascular and microvascular thrombosis. In this type of patients, the presence of kidney thrombosis was also reported. It was documented that COVID-19 patients have endothelial injury (vascular endotheliitis) which increases vascular permeability, and, in association with platelet activation, represents a pro-thrombotic condition that leads to a poor prognosis [33-38]. It was observed in COVID-19 patients (particularly in the severe cases) a high level of circulating complement components (C5a, C5b-9) and kidney and lung tissue depositions of C4d and C5b-9 (activation of the complement cascade in different organs), which promote inflammation and coagulation pathways. Platelet activation that promotes immunothrombosis is a result of SARS-CoV-2 binding platelets via ACE2 (angiotensin converting enzyme 2). Several small studies have highlighted thrombotic microangiopathy within glomeruli, acute glomerular endothelial cell injury and thrombi in the kidney. A marker that could demonstrate that inflammation has a role in the development of intravascular thrombi is the presence of neutrophils and neutrophils extracellular traps, released by activated neutrophils, aggregating with platelets in the kidneys and other organs [39-46].

Angiotensin converting enzyme 2 (ACE2)

SARS-CoV-2 enters into cells using ACE2 as a receptor. ACE2 converts angiotensin II to angiotensin 1-7 (Ang 1-7) that, in comparison with angiotensin II which has pro-inflammatory (pro-inflammatory cytokine release), pro-fibrotic, vasoconstrictor effect, has natriuretic, vasodilatory, anti-inflammatory and anti-fibrotic activity (Table 2). SARS-CoV-2 infection induces ACE2 membranal degradation which will imbalance renin-angiotensin-aldosterone system, with the reduction of angiotensin 1-7 and increase levels of angiotensin II, leads to fibrosis, hyperinflammation, microcirculatory dysfunction and hypercoagulability. In comparison with lungs, where the production of Ang 1-7 is independent of ACE2, in the kidneys it is majorly mediated by ACE2 that is prevalent in the proximal tubules [25,47,48].

TABLE 2. Effects of angiotensin 1-7 and angiotensin II [25,47,48]

Angiotensin 1-7	Angiotensin II
<ul style="list-style-type: none"> • Vasodilatation • Anti-fibrotic activity • Anti-inflammatory activity • Natriuretic activity 	<ul style="list-style-type: none"> • Activation of endothelium • Vasoconstriction • Activation of platelets • Pro-inflammatory cytokines release • Pro-fibrotic activity

Treatment related to AKI

A lot of drugs with nephrotoxic potential are used to treat patients with COVID-19, especially

those with severe forms. There have been reported some cases of vitamin C related oxalate nephropathy and tubulointerstitial nephritis secondary to the use of antiviral drugs [49, 50]. In patients with COVID-19 associated AKI, we need to consider the drugs we use for treatment as potential etiology of AKI.

CONCLUSIONS

COVID-19 mainly affects the lungs, but also other organs, including the kidneys. Acute tubular injury seems to be more common than prerenal azotemia in COVID-19 patients. Complement activation, inflammation with cytokine release, endothelial injury resulting in hypercoagulation and thrombotic microangiopathy have been often encountered in COVID-19 associated AKI. Different types of glomerular diseases have been reported in patients with COVID-19, but the most frequent form of glomerular disease associated with COVID-19 is collapsing glomerulopathy, more common in Afro-American patients frequently associating APOL1 risk genotypes. The drugs we use to treat COVID-19 must be also considered a cause of AKI. The etiology and pathophysiology of COVID-19 associated AKI seems to be complex, therefore, further studies to validate these findings are required.

REFERENCES

- Alberici F, Delbarba E, Manenti C, Econimo L, Valerio F, Pola A, et al.; Brescia Renal COVID Task Force. Management of Patients on Dialysis and With Kidney Transplantation During the SARS-CoV-2 (COVID-19) Pandemic in Brescia, Italy. *Kidney Int Rep.* 2020;5(5):580-585.
- Yang P, Wang X. COVID-19: a new challenge for human beings. *Cell Mol Immunol.* 2020;17(5):555-557.
- Huang C, Wang Y, Li X, Ren L, Zhao J, Hu Y, Zhang L, et al. Clinical features of patients infected with 2019 novel coronavirus in Wuhan, China. *Lancet.* 2020;395(10223):497-506.
- Chen N, Zhou M, Dong X, Qu J, Gong F, Han Y, Qiu Y, et al. Epidemiological and clinical characteristics of 99 cases of 2019 novel coronavirus pneumonia in Wuhan, China: a descriptive study. *Lancet.* 2020;395(10223):507-513.
- Wang D, Hu B, Hu C, Zhu F, Liu X, Zhang J, Wang B, Xiang H, et al. Clinical Characteristics of 138 Hospitalized Patients With 2019 Novel Coronavirus-Infected Pneumonia in Wuhan, China. *JAMA.* 2020;323(11):1061-1069.
- Stokes EK, Zambrano LD, Anderson KN, Marder EP, Raz KM, El Burai Felix S, Tie Y, Fullerton KE. Coronavirus Disease 2019 Case Surveillance - United States, January 22-May 30, 2020. *MMWR Morb Mortal Wkly Rep.* 2020;69(24):759-765.
- Guan WJ, Ni ZY, Hu Y, Liang WH, Ou CQ, He JX, Liu L, et al.; China Medical Treatment Expert Group for Covid-19. Clinical Characteristics of Coronavirus Disease 2019 in China. *N Engl J Med.* 2020;382(18):1708-1720.
- Cheng Y, Luo R, Wang K, Zhang M, Wang Z, Dong L, Li J, Yao Y, Ge S, Xu G. Kidney disease is associated with in-hospital death of patients with COVID-19. *Kidney Int.* 2020;97(5):829-838.
- Mohamed MM, Lukitsch I, Torres-Ortiz AE, Walker JB, et al. Acute kidney injury associated with Coronavirus Disease 2019 in urban New Orleans. *Kidney360.* 2020;1(7):614-622.
- Hirsch JS, Ng JH, Ross DW, Sharma P, Shah HH, et al.; Northwell COVID-19 Research Consortium; Northwell Nephrology COVID-19 Research Consortium. Acute kidney injury in patients hospitalized with COVID-19. *Kidney Int.* 2020;98(1):209-218.
- Chen T, Wu D, Chen H, Yan W, Yang D, Chen G, Ma K, et al. Clinical characteristics of 113 deceased patients with coronavirus disease 2019: retrospective study. *BMJ.* 2020;368:m1091.
- Zhou F, Yu T, Du R, Fan G, Liu Y, Liu Z, Xiang J, Wang Y, et al. Clinical course and risk factors for mortality of adult inpatients with COVID-19 in Wuhan, China: a retrospective cohort study. *Lancet.* 2020;395(10229):1054-1062.
- Ronco C, Reis T. Kidney involvement in COVID-19 and rationale for extracorporeal therapies. *Nat Rev Nephrol.* 2020;16(6):308-310.
- Kudose S, Batal I, Santoriello D, Xu K, Barasch J, et al. Kidney Biopsy Findings in Patients with COVID-19. *J Am Soc Nephrol.* 2020;31(9):1959-1968.
- Ng JH, Bijol V, Sparks MA, Sise ME, Izzedine H, Jhaveri KD. Pathophysiology and Pathology of Acute Kidney Injury in Patients With COVID-19. *Adv Chronic Kidney Dis.* 2020;27(5):365-376.

16. Inamdar S, Benias PC, Liu Y, Sejpal DV, Satapathy SK, Trindade AJ; Northwell COVID-19 Research Consortium. Prevalence, Risk Factors, and Outcomes of Hospitalized Patients With Coronavirus Disease 2019 Presenting as Acute Pancreatitis. *Gastroenterology*. 2020;159(6):2226-2228.e2.
17. Santoriello D, Khairallah P, Bomback AS, Xu K, Kudose S, et al. Postmortem Kidney Pathology Findings in Patients with COVID-19. *J Am Soc Nephrol*. 2020;31(9):2158-2167.
18. Golmai P, Larsen CP, DeVita MV, Wahl SJ, Weins A, Renne HG, Bijol V, Rosenstock JL. Histopathologic and Ultrastructural Findings in Postmortem Kidney Biopsy Material in 12 Patients with AKI and COVID-19. *J Am Soc Nephrol*. 2020;31(9):1944-1947.
19. Su H, Yang M, Wan C, Yi LX, Tang F, Zhu HY, Yi F, Yang HC, Fogo AB, Nie X, Zhang C. Renal histopathological analysis of 26 postmortem findings of patients with COVID-19 in China. *Kidney Int*. 2020;98(1):219-227.
20. Ye Q, Wang B, Mao J. The pathogenesis and treatment of the 'Cytokine Storm' in COVID-19. *J Infect*. 2020;80(6):607-613.
21. Husain-Syed F, Slutsky AS, Ronco C. Lung-Kidney Cross-Talk in the Critically Ill Patient. *Am J Respir Crit Care Med*. 2016; 194(4):402-414.
22. Nechemia-Arbely Y, Barkan D, Pizov G, Shriki A, Rose-John S, Galun E, Axelrod JH. IL-6/IL-6R axis plays a critical role in acute kidney injury. *J Am Soc Nephrol*. 2008; 19(6):1106-1115.
23. Sharma P, Uppal NN, Wanchoo R, Shah HH, et al; Northwell Nephrology COVID-19 Research Consortium. COVID-19-Associated Kidney Injury: A Case Series of Kidney Biopsy Findings. *J Am Soc Nephrol*. 2020; 31(9):1948-1958.
24. Miller SE, Brealey JK. Visualization of putative coronavirus in kidney. *Kidney Int*. 2020;98(1):231-232.
25. Legrand M, Bell S, Forni L, Joannidis M, Koyner JL, Liu K, Cantaluppi V. Pathophysiology of COVID-19-associated acute kidney injury. *Nat Rev Nephrol*. 2021; 17(11):751-764.
26. Wu H, Larsen CP, Hernandez-Arroyo CF, Mohamed MMB, et al. AKI and Collapsing Glomerulopathy Associated with COVID-19 and APOL1 High-Risk Genotype. *J Am Soc Nephrol*. 2020;31(8):1688-1695.
27. Peleg Y, Kudose S, D'Agati V, Siddall E, Ahmad S, Nickolas T, Kisselev S, Gharavi A, Canetta P. Acute Kidney Injury Due to Collapsing Glomerulopathy Following COVID-19 Infection. *Kidney Int Rep*. 2020;5(6):940-945.
28. Chandra P, Kopp JB. Viruses and collapsing glomerulopathy: a brief critical review. *Clin Kidney J*. 2013; 6(1):1-5.
29. Friedman DJ, Pollak MR. Apolipoprotein L1 and Kidney Disease in African Americans. *Trends Endocrinol Metab*. 2016; 27(4):204-215.
30. Uppal NN, Kello N, Shah HH, Khanin Y, De Oleo IR, Epstein E, et al. De Novo ANCA-Associated Vasculitis With Glomerulonephritis in COVID-19. *Kidney Int Rep*. 2020;5(11):2079-2083.
31. Prendecki M, Clarke C, Cairns T, Cook T, Roufousse C, et al. Anti-glomerular basement membrane disease during the COVID-19 pandemic. *Kidney Int*. 2020;98(3):780-781.
32. Suso AS, Mon C, Oñate Alonso I, Galindo Romo K, Juarez RC, et al. IgA Vasculitis With Nephritis (Henoch-Schönlein Purpura) in a COVID-19 Patient. *Kidney Int Rep*. 2020;5(11):2074-2078.
33. Ackermann M, Verleden SE, Kuehnel M, Haverich A, Welte T, et al. Pulmonary Vascular Endothelialitis, Thrombosis, and Angiogenesis in Covid-19. *N Engl J Med*. 2020;383(2):120-128.
34. Rapkiewicz AV, Mai X, Carsons SE, Pittaluga S, Kleiner DE, et al. Megakaryocytes and platelet-fibrin thrombi characterize multi-organ thrombosis at autopsy in COVID-19: A case series. *E Clinical Medicine*. 2020;24:100434.
35. Fox SE, Lameira FS, Rinker EB, Vander Heide RS. Cardiac Endotheliitis and Multisystem Inflammatory Syndrome After COVID-19. *Ann Intern Med*. 2020;173(12):1025-1027.
36. Varga Z, Flammer AJ, Steiger P, Haberecker M, Andermatt R, et al. Endothelial cell infection and endotheliitis in COVID-19. *Lancet*. 2020;395(10234):1417-1418.
37. Vassiliou AG, Keskinidou C, Jahaj E, Gallos P, Dimopoulou I, Kotanidou A, Orfanos SE. ICU Admission Levels of Endothelial Biomarkers as Predictors of Mortality in Critically Ill COVID-19 Patients. *Cells*. 2021; 10(1):186.
38. Leisman DE, Deutschman CS, Legrand M. Facing COVID-19 in the ICU: vascular dysfunction, thrombosis, and dysregulated inflammation. *Intensive Care Med*. 2020;46(6):1105-1108.
39. Pfister F, Vonbrunn E, Ries T, Jäck HM, Überla K, et al. Complement Activation in Kidneys of Patients With COVID-19. *Front Immunol*. 2021; 11:594849.
40. Cugno M, Meroni PL, Gualtierotti R, Griffini S, Grovetti E, et al. Complement activation in patients with COVID-19: A novel therapeutic target. *J Allergy Clin Immunol*. 2020;146(1):215-217.
41. Ince C. The central role of renal microcirculatory dysfunction in the pathogenesis of acute kidney injury. *Nephron Clin Pract*. 2014; 127(1-4):124-128.
42. Zhang S, Liu Y, Wang X, Yang L, Li H, Wang Y, Liu M, et al. SARS-CoV-2 binds platelet ACE2 to enhance thrombosis in COVID-19. *J Hematol Oncol*. 2020;13(1):120.
43. Hottz ED, Azevedo-Quintanilha IG, Palhinha L, Teixeira L, et al. Platelet activation and platelet-monocyte aggregate formation trigger tissue factor expression in patients with severe COVID-19. *Blood*. 2020; 136(11):1330-1341.
44. Taha M, Sano D, Hanoudi S, Esber Z, Elahi M, Gabali A, Chopra T, Draghici S, Samavati L. Platelets and renal failure in the SARS-CoV-2 syndrome. *Platelets*. 2021; 32(1):130-137.
45. Middleton EA, He XY, Denorme F, Campbell RA, Ng D, Salvatore SP, et al. Neutrophil extracellular traps contribute to immunothrombosis in COVID-19 acute respiratory distress syndrome. *Blood*. 2020; 136(10):1169-1179.
46. El Shamy O, Munoz-Casablanca N, Coca S, Sharma S, Lookstein R, Uribarri J. Bilateral Renal Artery Thrombosis in a Patient With COVID-19. *Kidney Med*. 2021; 3(1):116-119.
47. Xu Z, Li W, Han J, Zou C, Huang W, Yu W, Shan X, Lum H, Li X, Liang G. Angiotensin II induces kidney inflammatory injury and fibrosis through binding to myeloid differentiation protein-2 (MD2). *Sci Rep*. 2017; 7:44911.
48. Abassi Z, Higazi AAR, Kinaneh S, Armaly Z, Skorecki K, Heyman SN. ACE2, COVID-19 Infection, Inflammation, and Coagulopathy: Missing Pieces in the Puzzle. *Front Physiol*. 2020;11:574753.
49. Binois Y, Hachad H, Salem JE, Charpentier J, Lebrun-Vignes B, Pène F, Cariou A, Chiche JD, Mira JP, Nguyen LS. Acute Kidney Injury Associated With Lopinavir/Ritonavir Combined Therapy in Patients With COVID-19. *Kidney Int Rep*. 2020;5(10):1787-1790.
50. Fontana F, Cazzato S, Giovanella S, Ballestri M, Leonelli M, Mori G, et al. Oxalate Nephropathy Caused by Excessive Vitamin C Administration in 2 Patients With COVID-19. *Kidney Int Rep*. 2020;5(10):1815-1822.